# Biphasic Capnogram in a Single-Lung Transplant Recipient: A Case Report

Hardeep S Rai MD, Justin K Boehm RRT, and James K Stoller MD MSc FAARC

Capnography is a graphic representation of the carbon dioxide concentration in the airways plotted against time. We report an unusual biphasic-shaped capnogram in a single-lung transplant recipient. In keeping with the only 2 prior reports of which we are aware, we ascribe the unusual biphasic pattern to differential emptying of the native and transplanted lungs. This experience reminds respiratory clinicians of the value of capnometry as a monitoring tool and hopefully will heighten awareness regarding the diagnostic value of usual and unusual capnographic patterns. *Key words: capnometry; single-lung transplantation; biphasic carbon dioxide excretion waveform.* [Respir Care 2014;59(8):e108–e109. © 2014 Daedalus Enterprises]

### Introduction

Capnography is a graphic representation of the carbon dioxide concentration in the airways plotted against time. Capnography has become a standard of care in monitoring patients who are intubated and mechanically ventilated, as it allows approximation of the patient's  $P_{aCO_2}$ . The configuration of the capnogram has been reported to be diagnostically helpful, for example, the shape may have a delayed rise as in COPD or a dip that has been ascribed to the recovery of diaphragmatic function following paralysis. Continuous capnography during intubation helps in confirming tracheal intubation, monitoring the integrity of the endotracheal tube and ventilator circuit, assisting with the titration of mechanical ventilatory support, assessing pulmonary capillary blood flow, and monitoring for extubation readiness.<sup>1-3</sup>

## **Case Report**

This report describes an unusual biphasic-shaped capnogram in a single-lung transplant recipient. The patient was

DOI: 10.4187/respcare.02797

a 68-y-old male, 84 pack-year former smoker who underwent a right single-lung transplantation for very severe COPD (FEV1 0.46 L [15% predicted], FVC 1.38 L [33% predicted], FEV<sub>1</sub>/FVC 0.33). A quantitative ventilationperfusion scan performed prior to surgery showed rightlung and left-lung perfusion at 43.5% and 56.5%, respectively. The patient was initially orally intubated for surgery and later underwent tracheostomy tube placement when the need for prolonged mechanical ventilation became clear. Post-transplant chest radiography showed marked hyperinflation of the native lung with encroachment into the contralateral transplanted chest. The postoperative course was complicated by multiple infections (including multidrug-resistant Pseudomonas and Mycobacterium aviumintracellulare), repeated inability to wean from mechanical ventilation (with the longest duration of spontaneous breathing being 15 h despite maneuvers like bronchoscopic decompression and transient placement of bronchial blockers in the main bronchus of the native lung), and ultimately long-term ventilator dependence with a 10-month course in the weaning unit to date. The patient was mechanically ventilated with various modes, including pressure support (from 8 to 15 cm  $H_2O$ ) and pressure control modes, with an  $F_{IO_2}$  of 0.35, inspiratory pressure of 16, breathing frequency of 24 breaths/min, PEEP of 5 cm H<sub>2</sub>O, inspiratory time of 0.80 s, and an inspiratory time/expiratory time of 1:2.1. Exhaled tidal volume was noted to be 470 mL. Monitoring with a mainstream continuous capnometer (Solar 8000i V5 with single-parameter module, GE Healthcare, Madison, Wisconsin) showed end-tidal CO<sub>2</sub> values in the mid 30 to low 40 mm Hg range but an unusual

Respiratory Care • August 2014 Vol 59 No 8

The authors are affiliated with the Respiratory Institute, Cleveland Clinic, Cleveland, Ohio.

The authors have disclosed no conflicts of interest.

Correspondence: Hardeep S Rai MD, Respiratory Institute, Cleveland Clinic, A-90, Cleveland, OH 44195. E-mail: raih@ccf.org.

Copyright (C) 2014 Daedalus Enterprises ePub ahead of print papers have been peer-reviewed, accepted for publication, copy edited and proofread. However, this version may differ from the final published version in the online and print editions of RESPIRATORY CARE

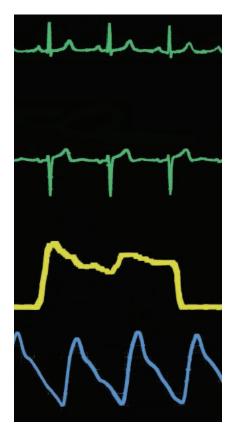

Fig. 1. Telemetry showing biphasic capnograph (yellow), pulse oximetry (blue), and electrocardiograph (green) after single-lung transplantation.

biphasic capnogram (Fig. 1). This biphasic pattern differs from the usual pattern, in which the value of the exhaled  $CO_2$  progressively rises over time as the patient exhales and oscillates at the same frequency as the patient's breathing frequency.<sup>4</sup>

# Discussion

In keeping with the 2 earlier reports of biphasic capnograms in the setting of prior single-lung transplantation,<sup>5,6</sup> we suspect that this unusual biphasic pattern reflects differential ventilation of the 2 lungs, with the initial peak reflecting allograft emptying (given the relatively preserved compliance and airway resistance of the transplanted lung) and the delayed peak representing the slowed emptying of the emphysematous native lung. The differential ventilation is a reflection of differences in ventilation/perfusion ratios between the lungs. Notably, in contrast to the report by Srinivasa et al,<sup>6</sup> this pattern of the capnogram seemed consistent and persistent over the patient's protracted course in the weaning unit and did not vary over short time intervals.

Abnormal configurations of the capnogram reflecting presumed differential lung emptying have been described previously in the setting of kyphoscoliosis<sup>7</sup> and right mainstem bronchial intubation,<sup>8</sup> neither of which was present in our patient. Also, the configuration of our patient's capnogram is different from the so-called curare cleft, which has been ascribed to the recovery of diaphragmatic function and spontaneous breathing following fading pharmacologic paralysis.

In summary, we report what is, to our knowledge, the third reported experience of a biphasic capnogram in a patient who had undergone single-lung transplantation. Clinicians should be vigilant about the presence and diagnostic implications of abnormal capnographic shapes and should recognize the biphasic capnogram as a manifestation of differential lung ventilation, which can occur following single-lung transplantation. To the extent that this finding is uniquely identifiable by capnography, this experience lends support to more widespread use of capnometry in managing mechanically ventilated patients.

#### REFERENCES

- Walsh BK, Crotwell DN, Restrepo RD. Capnography/capnometry during mechanical ventilation: 2011. Respir Care 2011;56(4):503-509.
- Cheifetz IM, Myers TR. Should every mechanically ventilated patient be monitored with capnography from intubation to extubation? Respir Care 2007;52(4):423-438; discussion 438-442.
- Anderson CT, Breen PH. Carbon dioxide kinetics and capnography during critical care. Crit Care 2000;4(4):207-215.
- Ortega R, Connor C, Kim S, Djang R, Patel K. Monitoring ventilation with capnography. N Engl J Med 2012;367(19):e27.
- Williams EL, Jellish WS, Modica PA, Eng CC, Tempelhoff R. Capnography in a patient after single lung transplantation. Anesthesiology 1991;74(3):621-622.
- Srinivasa V, Kodali BS, Hartigan PM. Evolving capnograms after single lung transplant. Anesth Analg 2004;98(5):1504.
- Nichols KP, Benumof JL. Biphasic carbon dioxide excretion waveform from a patient with severe kyphoscoliosis. Anesthesiology 1989; 71(6):986-987.
- Gilbert D, Benumof JL. Biphasic carbon dioxide elimination waveform with right mainstem bronchial intubation. Anesth Analg 1989; 69(6):829-832.

Respiratory Care • August 2014 Vol 59 No 8

Copyright (C) 2014 Daedalus Enterprises ePub ahead of print papers have been peer-reviewed, accepted for publication, copy edited and proofread. However, this version may differ from the final published version in the online and print editions of RESPIRATORY CARE